F I G. 1



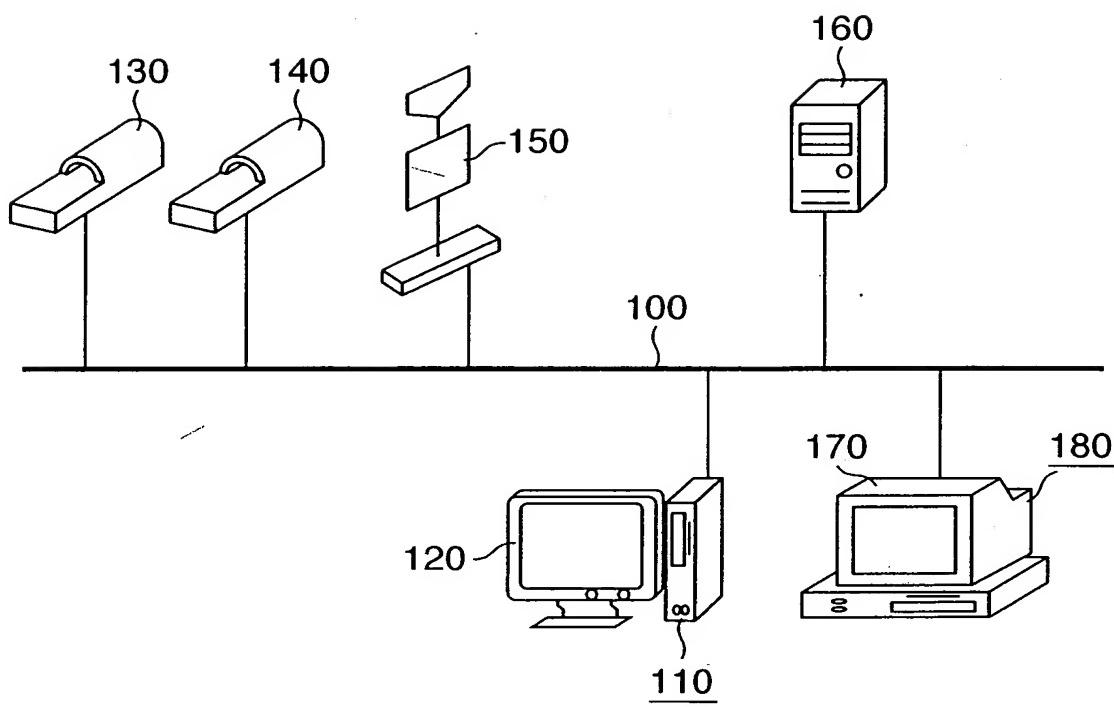

F I G. 2

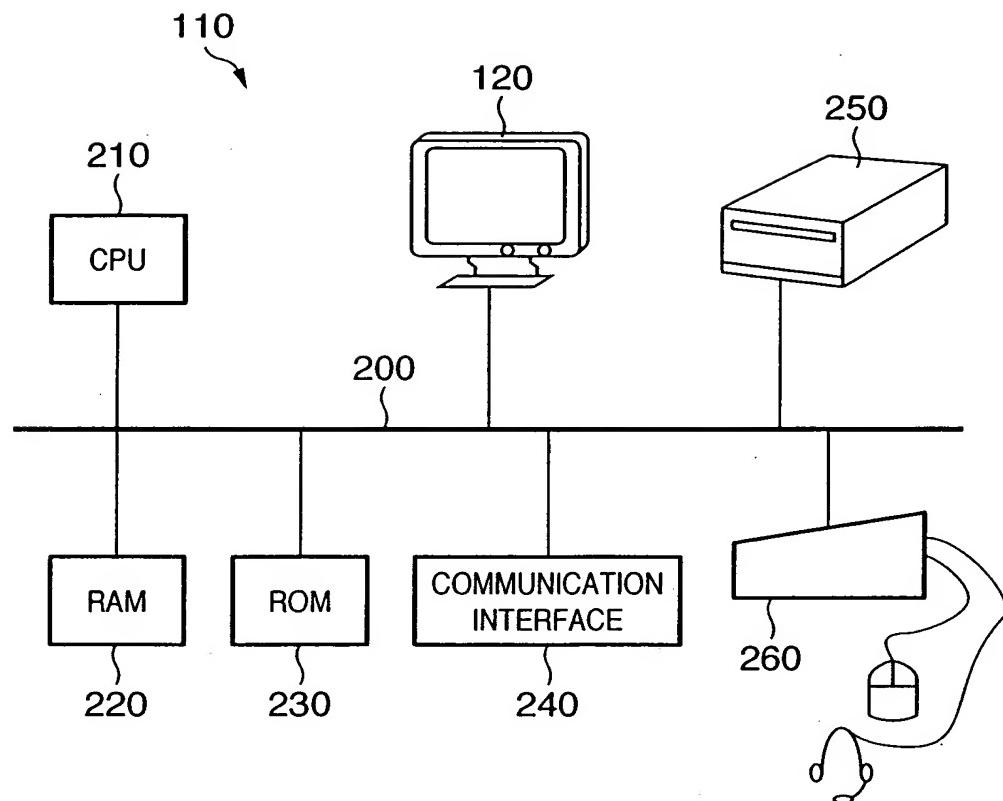

FIG. 3

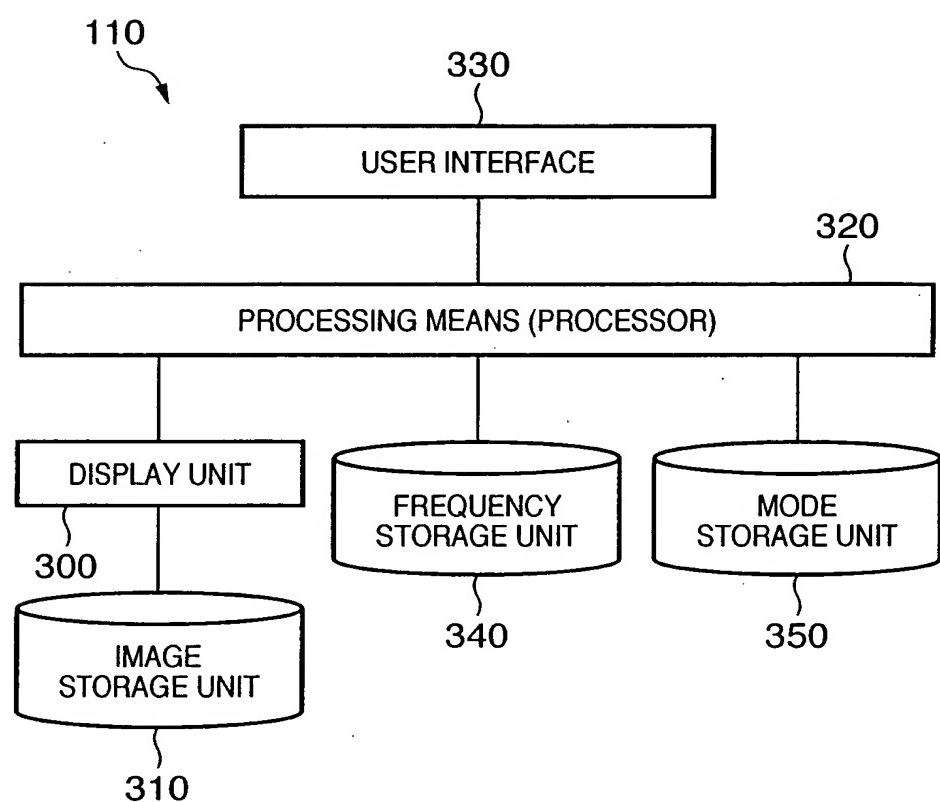

FIG. 4



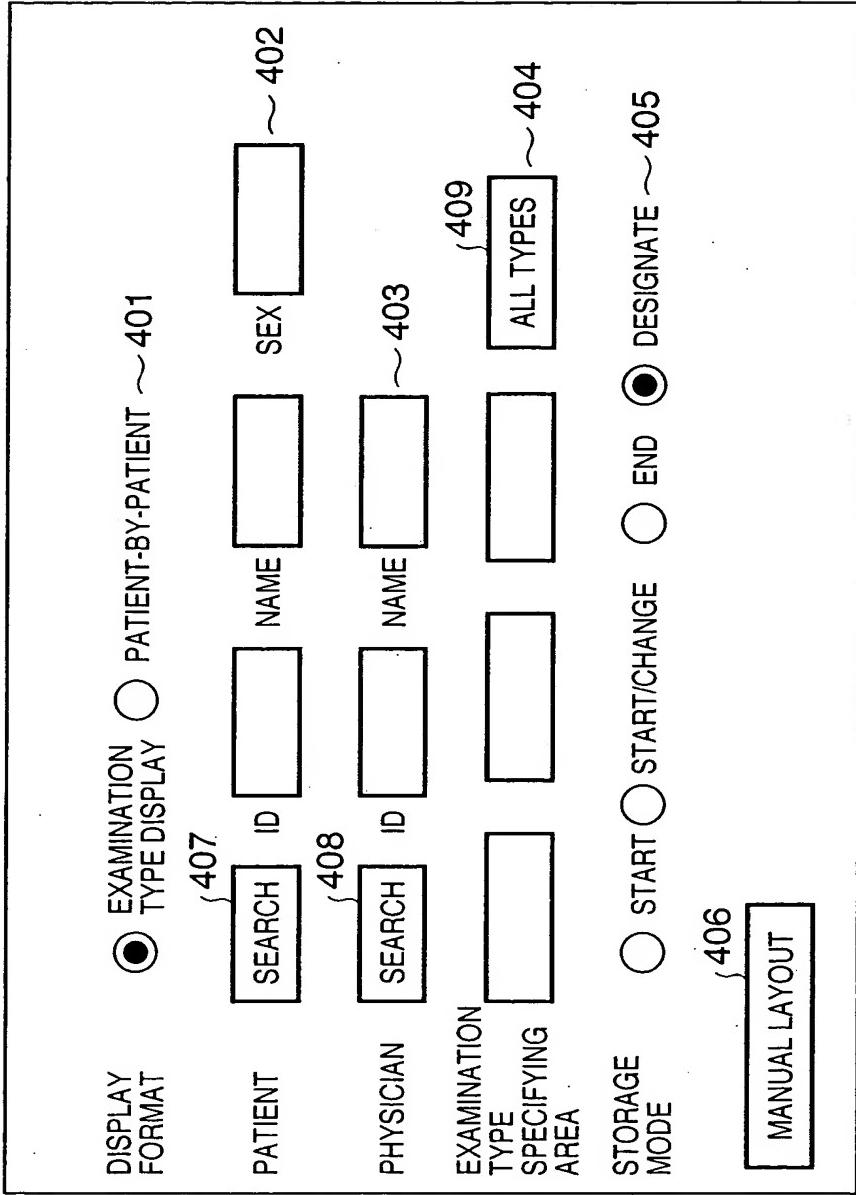

F I G. 5

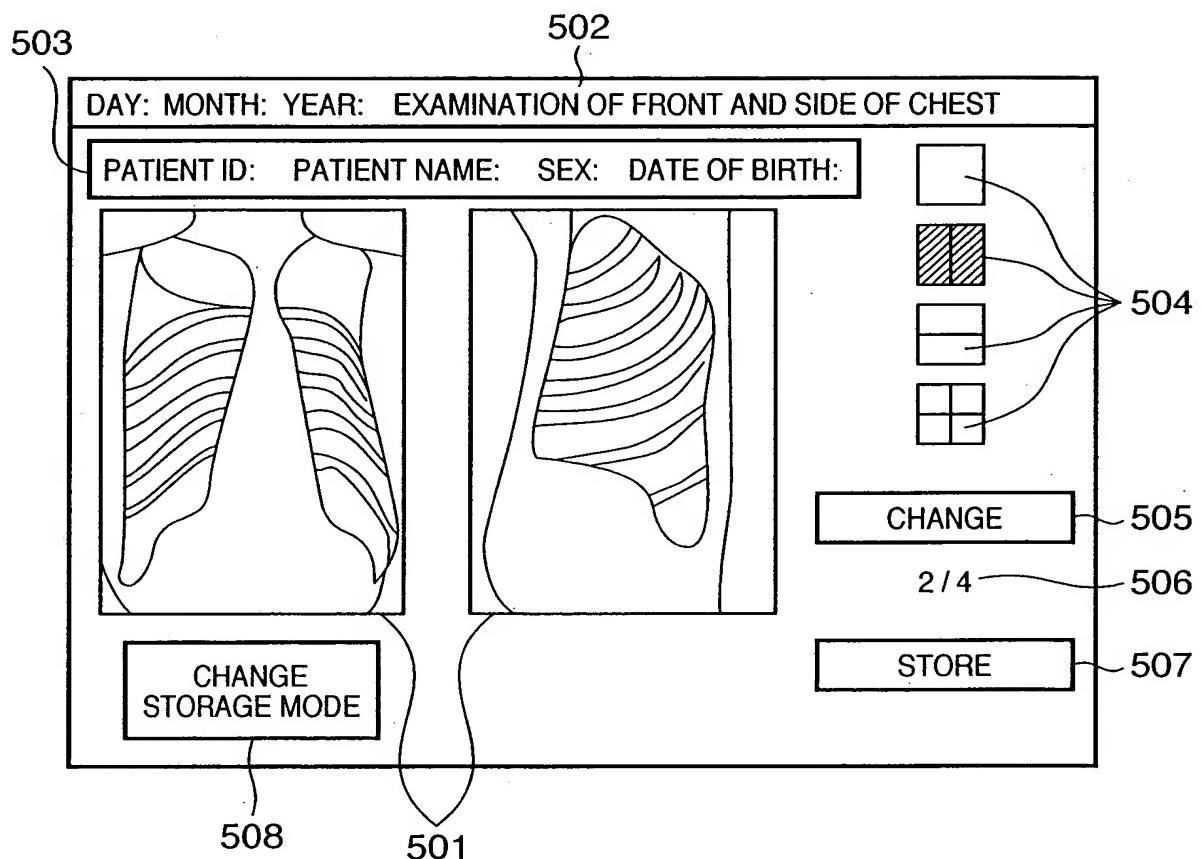

6/18

FIG. 6

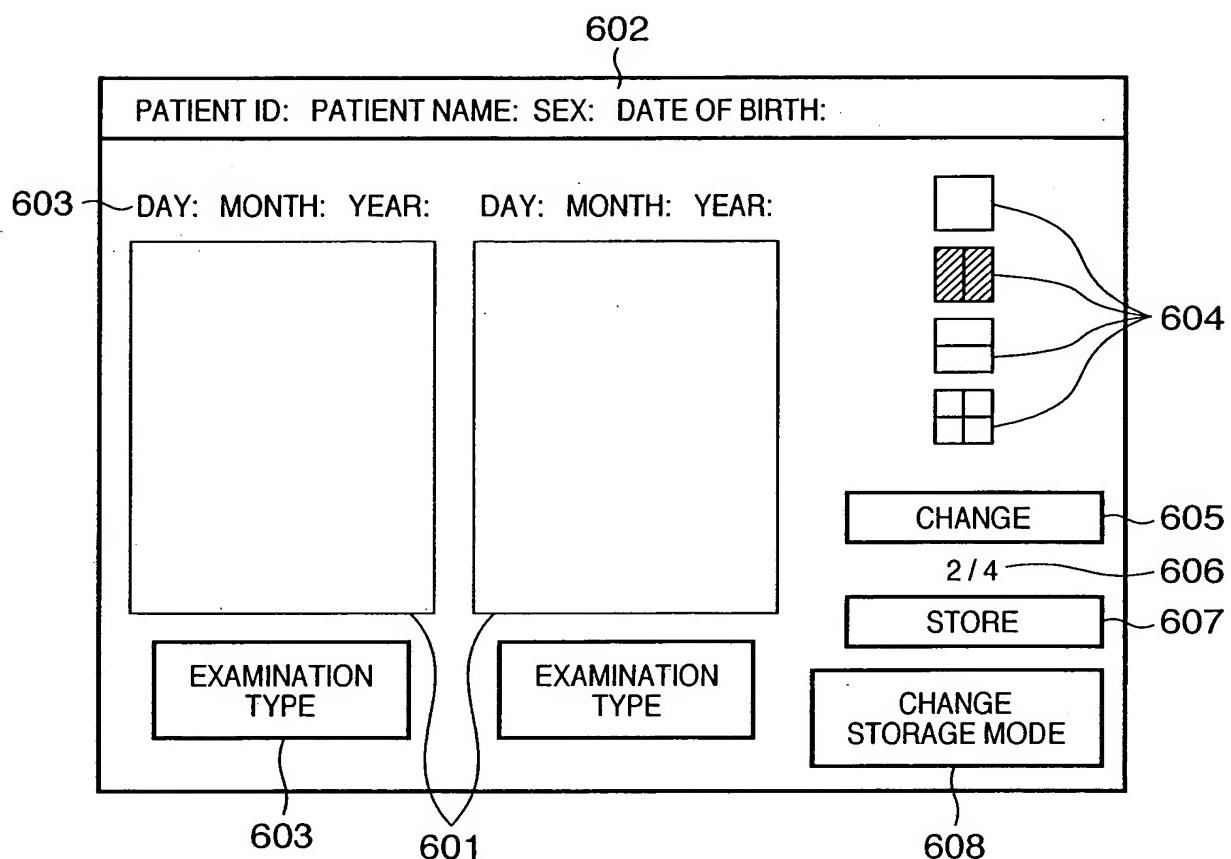

FIG. 7



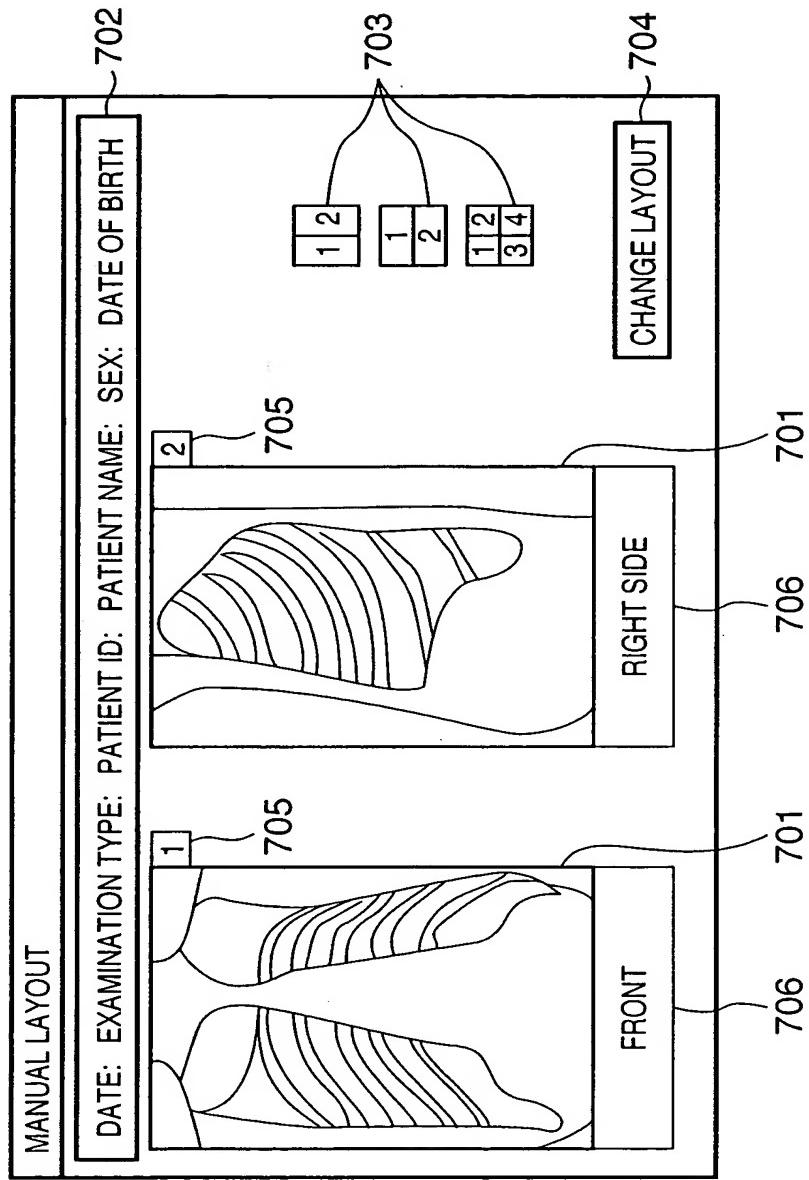

8/18

FIG. 8



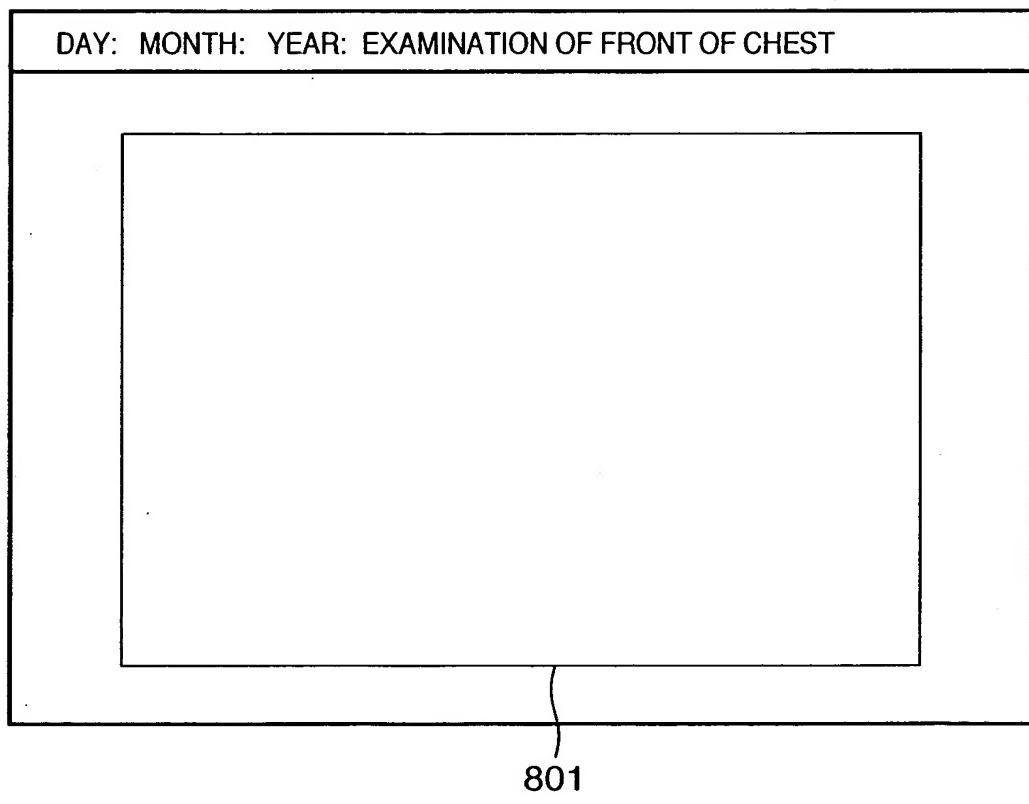

EXAMINATION OF THE CHEST AND PLEURAE

CLINICAL RECORD NO. 114
NAME OF PATIENT: JAMES M. HARRIS

AGE: 25
SEX: MALE
DATE: 8/18/63

9/18

FIG. 9

DAY: MONTH: YEAR: EXAMINATION OF FRONT AND SIDE OF CHEST	
	
901	902

10/18

FIG. 10



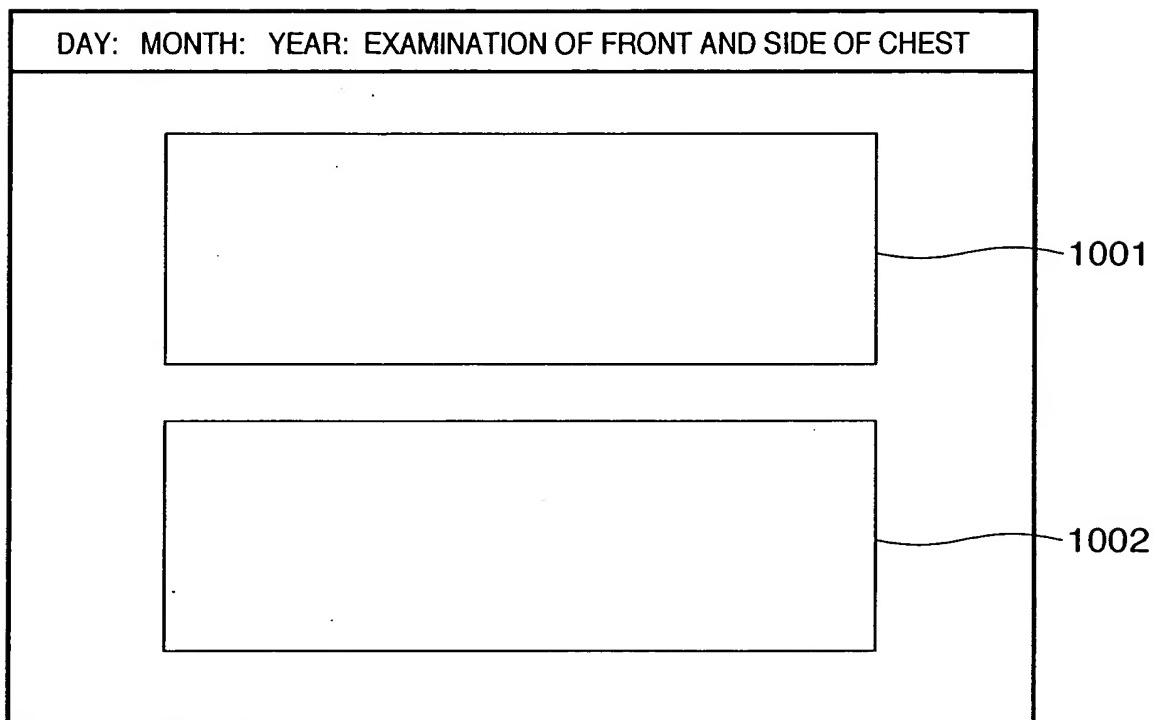

1001: LEFT SIDE OF CHEST

1002: RIGHT SIDE OF CHEST

1003: BACK OF CHEST

11/18

FIG. 11



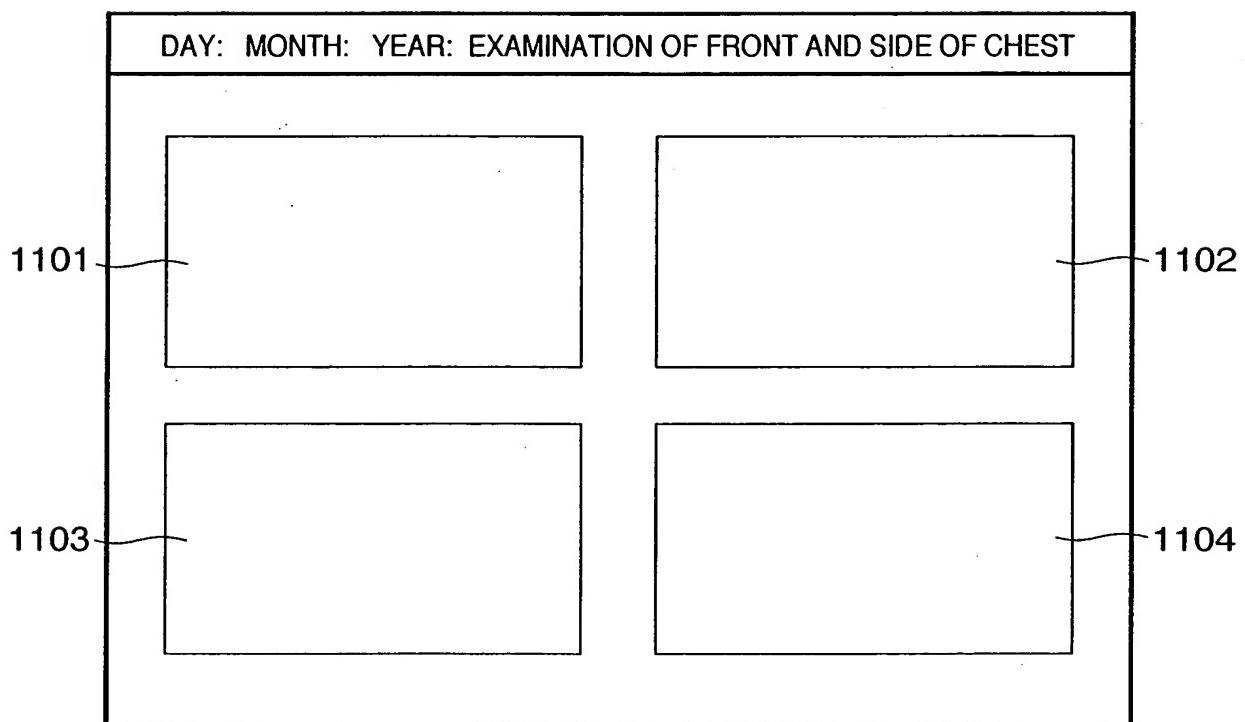

WITNESS TO THE EXAMINATION: DR. JAMES M. HARRIS

RECORDED BY DR. JAMES M. HARRIS

DR. JAMES M. HARRIS

FIG. 12

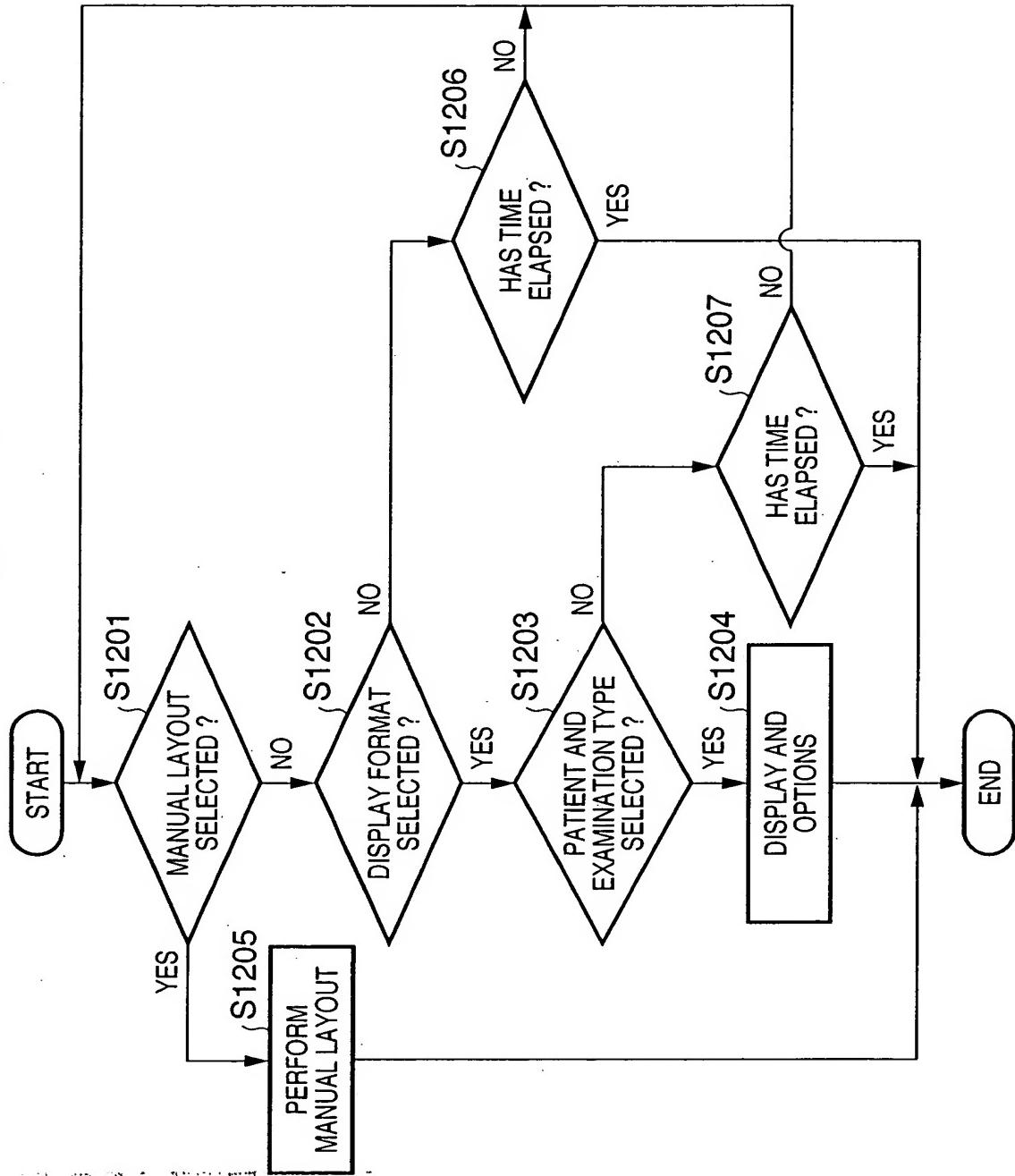

FIG. 13

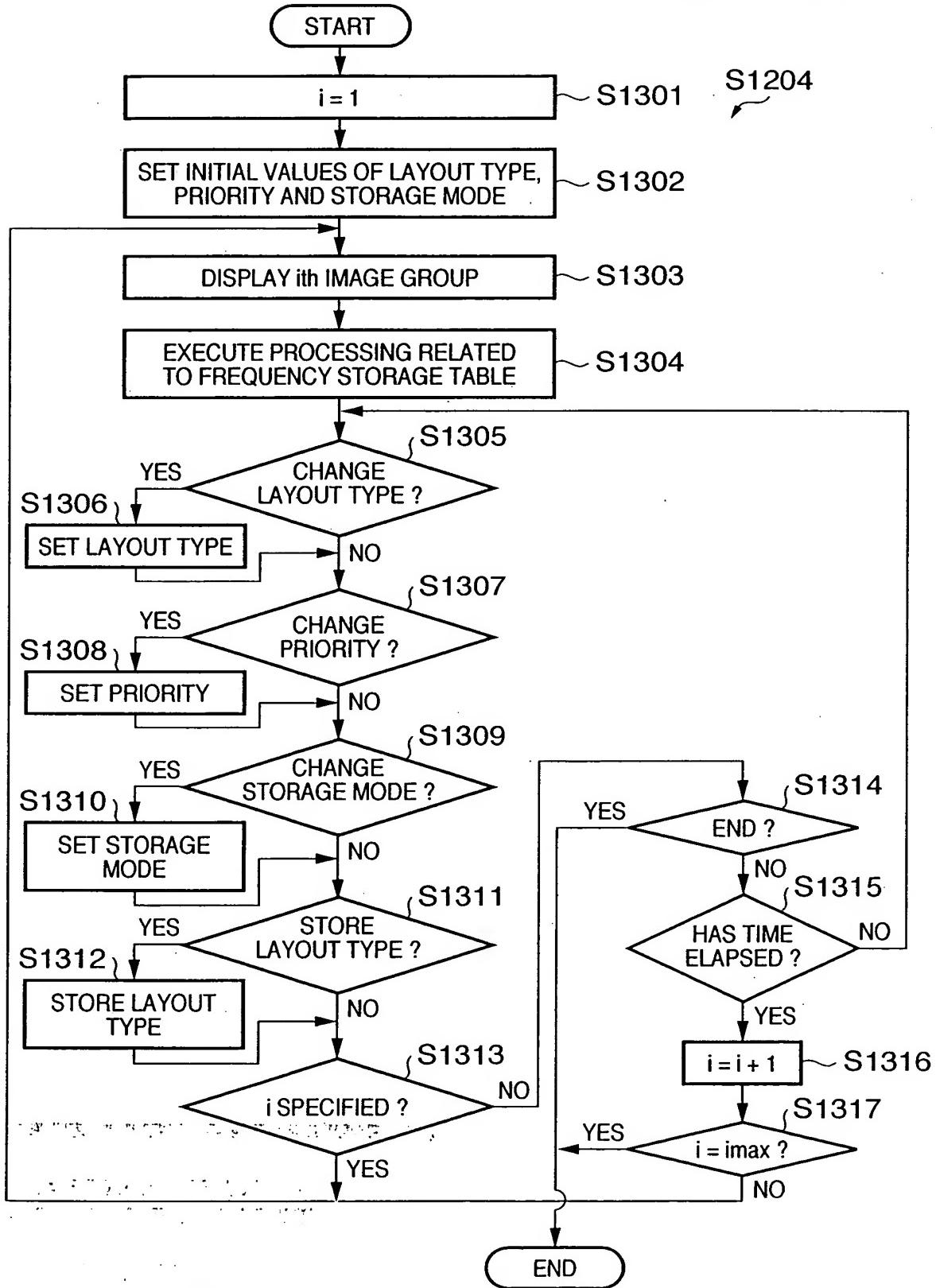

FIG. 14

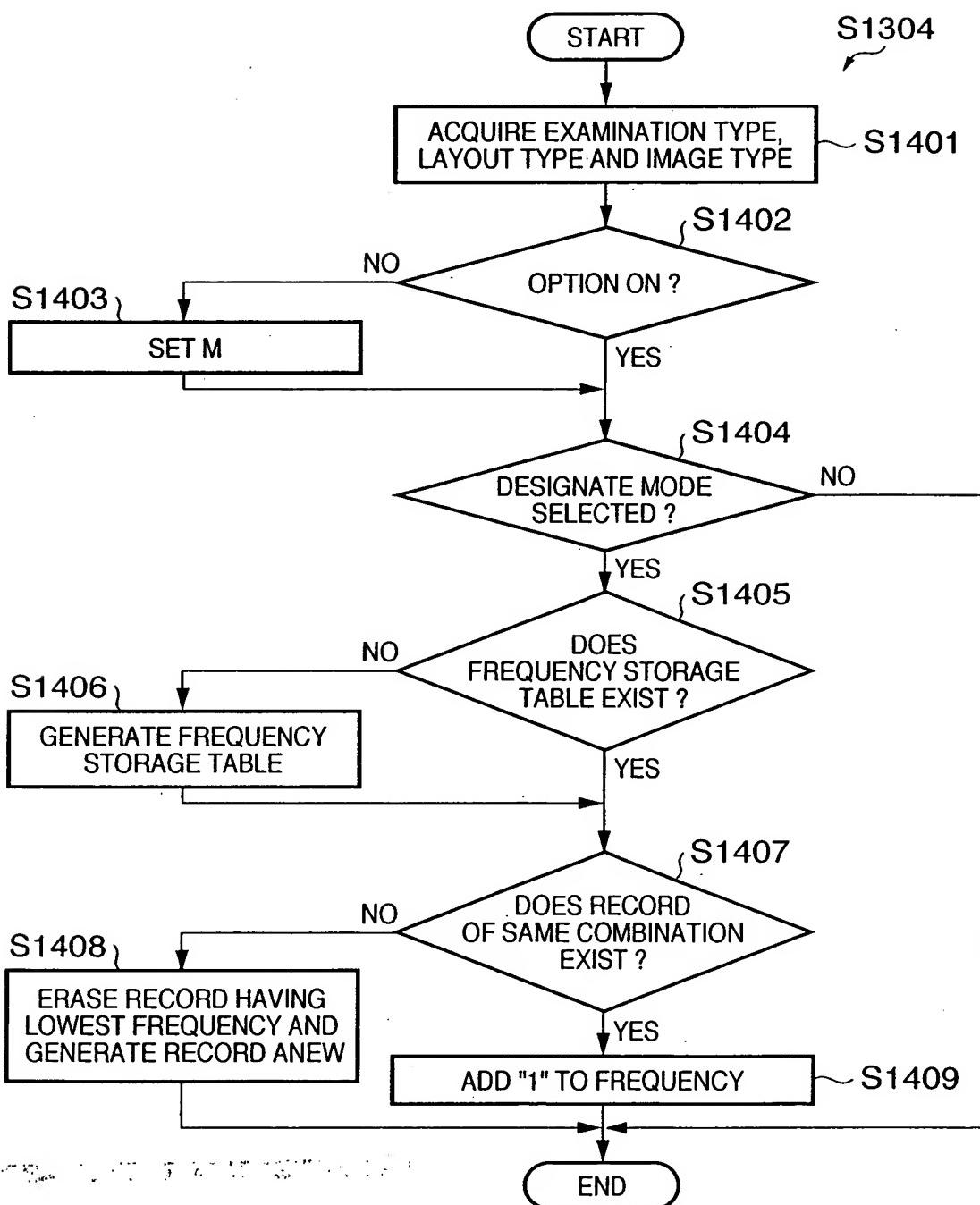

FIG. 15

EXAMINATION TYPE		EXAMINATION OF FRONT AND SIDE OF CHEST							
LAYOUT TYPE		POSITION 1	POSITION 2	POSITION 3	POSITION 4	FREQUENCY	READER	FREQUENCY RANK	FINAL USE
TWO IMAGES HORIZONTALLY	SIDE OF CHEST	FRONT OF CHEST				10 TIMES	A 2 TIMES B 8 TIMES	2	B
TWO IMAGES HORIZONTALLY	FRONT OF CHEST	SIDE OF CHEST				12 TIMES	C 12 TIMES	1	C
TWO IMAGES VERTICALLY	FRONT OF CHEST	SIDE OF CHEST				2 TIMES	A 2 TIMES	4	A O
ONE IMAGE	FRONT OF CHEST					3 TIMES	A 1 TIMES B 1 TIMES C 1 TIMES	3	

FIG. 16

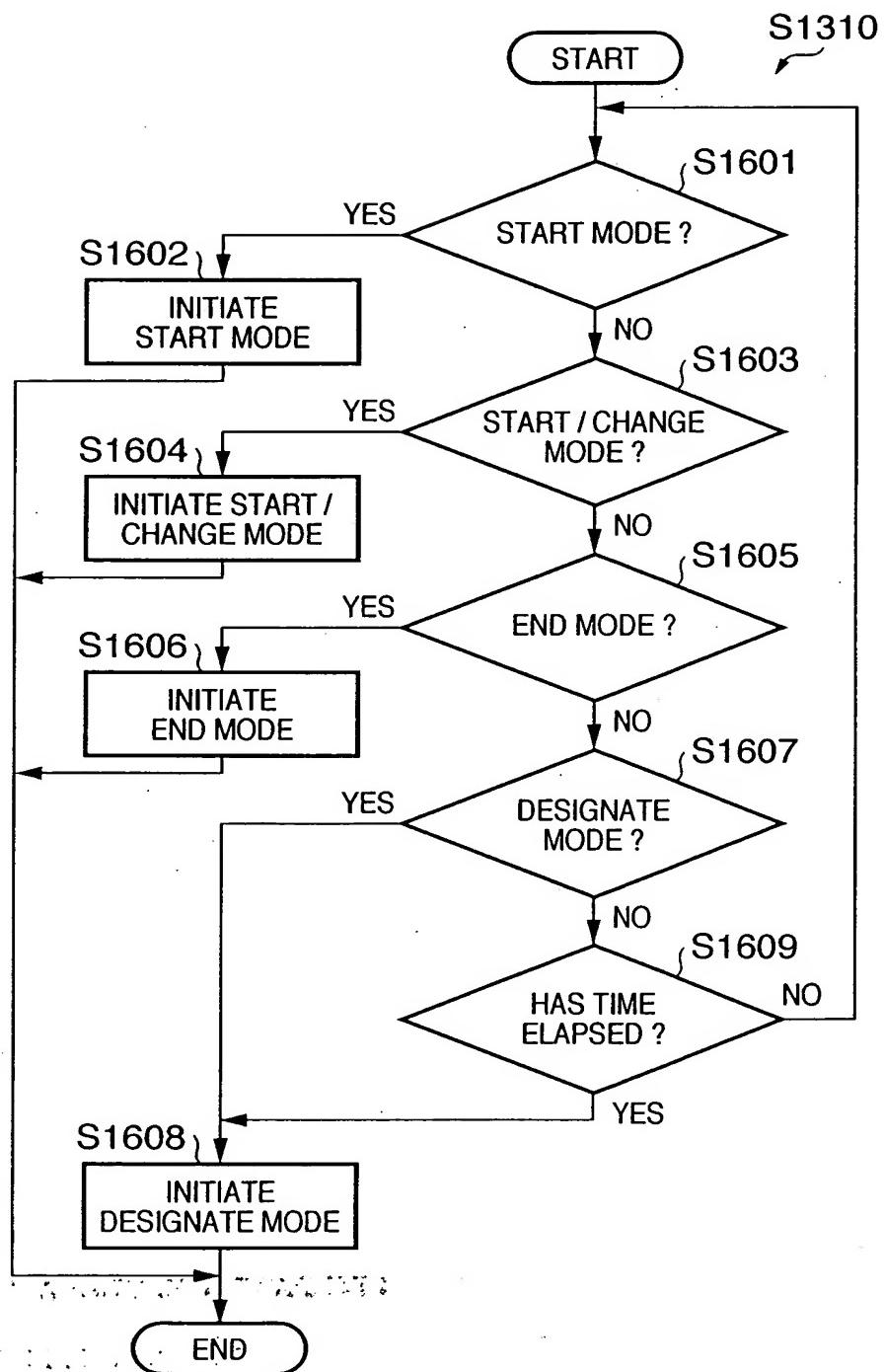

FIG. 17

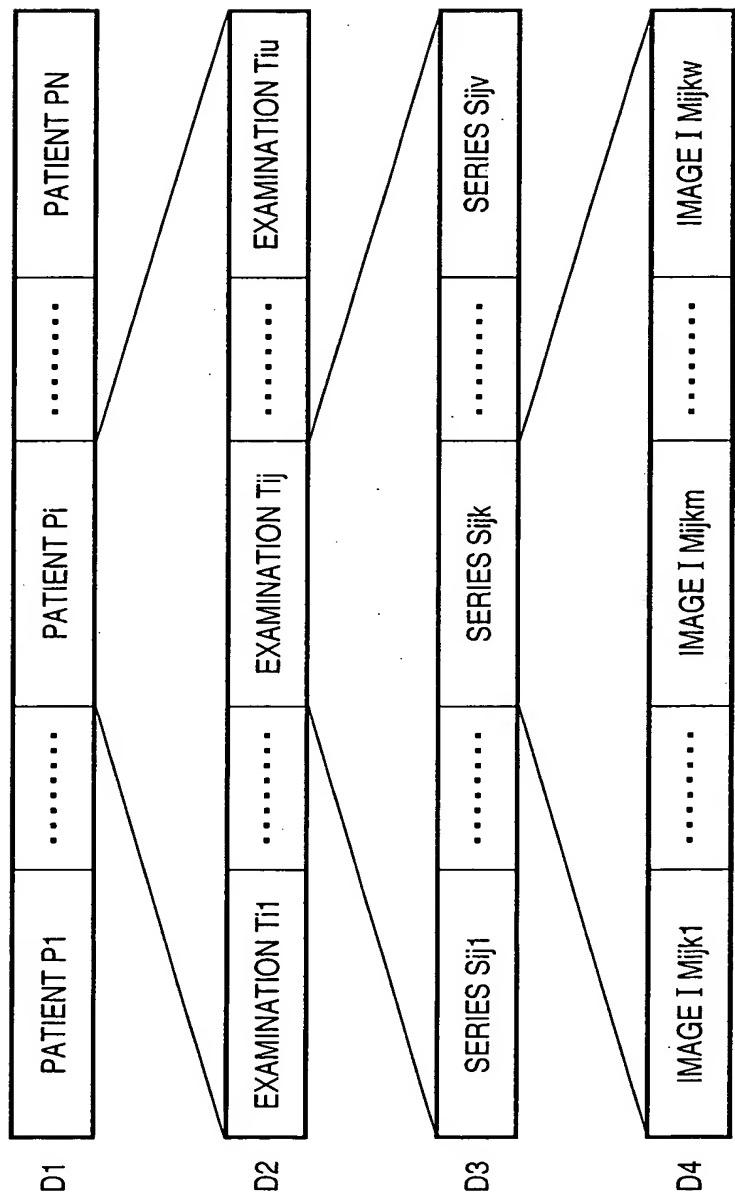

F I G. 18

